

Journal of Medical Case Reports

Open Access



Extra-ampullary Peutz–Jeghers polyp causing duodenal intussusception leading to biliary obstruction: a case report

W. S. L. De Silva^{1*}, A. A. Pathirana², B. D. Gamage², D. S. Manawasighe¹, B. Jayasundara¹ and **Extriviandeniva**³

Abstract

È

Background: Duodenal Peutz–Jeghers polyp is a rare cause of duodenal or biliary obstruction. However, a sporadic Peutz–Jeghers polyp leading to simultaneous biliary and duodenal obstruction has not been reported.

Case presentation: We report a case of a 25-year-old Sri Lankan woman presenting with features of recurrent upper small intestinal obstruction and biliary obstruction. She had clinical as well as biochemical evidence of intermittent biliary obstruction. Evidence of duodenal intussusception was found in a computed tomography enterogram and a duodenal polyp was noted as the lead point. Marked elongation and distortion of her lower common bile duct with intrahepatic duct dilatation was also noted and the ampulla was found to be on the left side of the midline pulled toward the intussusceptum. Open polypectomy and reduction of intussusception were done and she became fully asymptomatic following surgery. Histology of the resected specimen was reported as a typical "Peutz–Jeghers polyp". As there was not enough evidence to diagnose Peutz–Jeghers syndrome this was considered to be a sporadic Peutz–Jeghers polyp.

Conclusion: Rare benign causes such as a duodenal polyp should be considered and looked for in initial imaging, when the cause for concurrent biliary and intestinal obstruction is uncertain, particularly in young individuals.

Keywords: Peutz–Jeghers polyp, Duodenal intussusception, Biliary obstruction, Small bowel obstruction, Case report

Background

Duodenal polyps are commonly found as an incidental finding during endoscopic evaluations of the upper gastrointestinal (GI) tract. The prevalence of duodenal polyposis in routine upper GI endoscopies is 1.5 % [1]. These polyps rarely obstruct the lumen of the duodenum or become the lead point of a duodenal intussusception. Literature on such lesions resulting in biliary obstruction together with intestinal obstruction is rare. Peutz–Jeghers polyps occur as sporadic lesions or as a part of Peutz–Jeghers syndrome (PJS). They account for 1.8 % of all duodenal polyps [1]. Diagnosis of these polyps is readily made as they show characteristic histological features. Here we report our management experience of a young woman with a sporadic Peutz–Jeghers

* Correspondence: supun85@gmail.com

BioMed Central

polyp causing a duodenal intussusception with simultaneous duodenal and biliary obstruction.

Case presentation

A 25-year-old Sri Lankan woman presented with several episodes of central abdominal pain, abdominal fullness, and non-projectile vomiting for 1-week duration. The vomitus was non-bilious, with undigested food particles and was noted particularly 1 to 2 hours after meals. Episodes of vomiting were accompanied with colicky central abdominal pain but these symptoms were only mild and between attacks she was completely asymptomatic. As she had had at least five similar episodes over the last 3 years, she sought medical advice. Most of those episodes were self-limiting, but she had a couple of hospital admissions during which she was managed conservatively. During one episode, she had noticed pruritus and darkening of urine as well, which again resolved spontaneously. She had undergone an upper GI endoscopy 1 year earlier which did not provide a positive finding.

© 2016 The Author(s). **Open Access** This article is distributed under the terms of the Creative Commons Attribution 4.0 International License (http://creativecommons.org/licenses/by/4.0/), which permits unrestricted use. distribution, and reproduction in any medium, provided you give appropriate credit to the original author(s) and the source, provide a link to the Creative Commons license, and indicate if changes were made. The Creative Commons Public Domain Dedication waiver (http://creativecommons.org/publicdomain/zero/1.0/) applies to the data made available in this article, unless otherwise stated.

¹Post-Graduate Institute of Medicine, University of Colombo, Colombo, Sri Lanka Full list of author information is available at the end of the article

De Silva et al. Journal of Medical Case Reports (2016) 10:196

She had a past history of rectal polypectomy, at the age of 16 years, when she was investigated for painless per rectal bleeding, the histology of which was consistent with a tubular adenoma. Follow-up colonoscopies had not detected any further polyps.

On examination, she had a body mass index of 20.3 kg/ m^2 . She had a few scratch marks on her trunk and upper limbs confirming pruritus. She was not icteric or febrile. An abdominal examination was unremarkable and her gall bladder was not palpable. Succussion splash was not elicited. There was no mucocutaneous pigmentation.

There was biochemical evidence of biliary obstruction with alkaline phosphatase (ALP) of 896 IU/L, a total bilirubin of 2.6 mg/dl and direct bilirubin of 2.2 mg/dL. An iltrasound scan of her abdomen detected intrahepatic and extrahepatic duct dilatation with a dilated common bile duct (CBD) of 11.5 mm without evidence of gallstones or CBD stones. She was found positive for fecal occult blood and was subjected to upper GI endoscopy and colonoscopy both of which were negative. Plain radiographies of her chest and abdomen were unremarkable. She was further investigated with a computed tomography (CT) enterogram and a magnetic resonance cholangiopancreatogram (MRCP). The CT enterogram revealed a large soft tissue mass causing duodenal intussusception into her proximal jejunum. Her CBD was found to be stretched to the left of the midline resulting in its dilatation of up to 12 mm at the lower end. MRCP also confirmed the absence of gall stones and other filling defects in her CBD (Figs. 1, 2 and 3). Based on these findings she underwent a small bowel enteroscopy which demonstrated a large duodenal polyp, originating from the second part of her duodenum and intussuscepting into the proximal jejunum beyond the duodenojejunal junction. The major duodenal papilla appeared stretched and elongated along the long axis of her duodenum. The rest of the enteroscopy study was normal. A biopsy was not taken because of the presence of intussusception.

Even though it was possible to negotiate the scope beyond the polyp it was decided to go ahead with open surgery after two multidisciplinary team meetings because of the large size of the polyp, its critical location, and the presence of the intussusception. An intraoperative upper GI endoscopy was performed to localize the polyp because the polyp was not readily palpable through her duodenal wall. An oblique duodenotomy was done and a large polyp with a broad and long stalk was found. The origin of the stalk was at the second part of her duodenum, 1 cm below the ampulla. A polypectomy was done and the intussusception was reduced and the duodenum was closed transversely with 5/0 polydioxanone sutures (Figs. 4 and 5). She had an uncomplicated recovery and was discharged on sixth postoperative day.

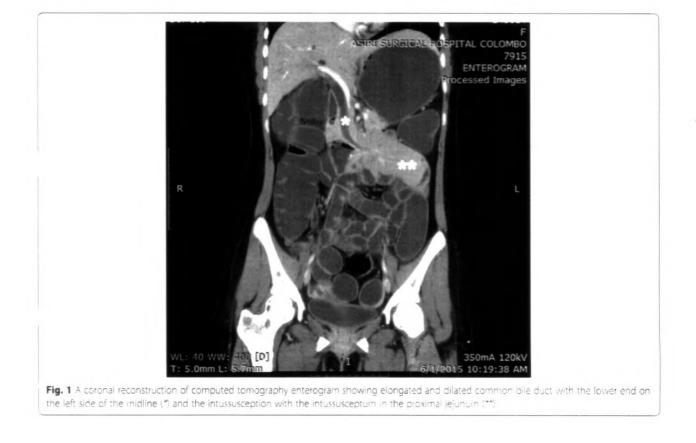

De Silva et al. Journal of Medical Case Reports (2016) 10:196

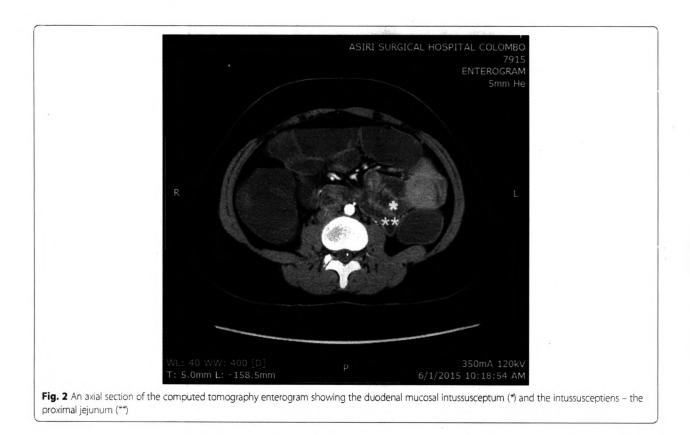

On macroscopic examination the specimen was a polyp of $50 \times 45 \times 30$ mm in size with a broad, 20 mm long stalk (Fig. 5). On microscopic examination it was composed of a branching villous structure of small intestinal mucosa containing a core of smooth muscle. The overlapping mucosa was histologically normal. Thus, microscopically this was a hamartomatous polyp consistent with a Peutz–Jeghers polyp [2] (Figs. 6 and 7).

Our patient became completely asymptomatic following surgery. She is followed up in general surgical clinic

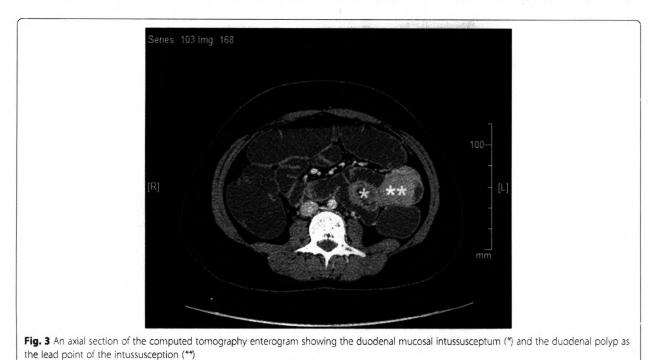

Page 4 of 5

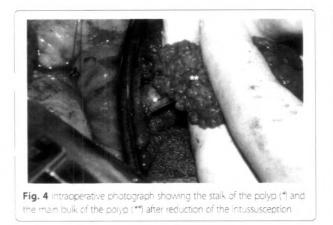

and is scheduled for routine upper GI endoscopy surveillance every 3 years.

Discussion

A non-ampullary duodenal polyp is a rare cause of biliary obstruction [3–6]. In several case reports juxta-ampullary polyps have caused both biliary and duodenal obstruction due to their large size [3–5]. Gentile *et al.* have reported a case of ampullary distortion following open duodenal polypectomy, as the culprit for biliary obstruction [6]. Duodenal intussusception due to Peutz–Jeghers polyposis has also been reported [3, 6]. However, to the best of our .nowledge a case of a Peutz–Jeghers polyp causing duodenal intussusception resulting in both duodenal and biliary obstruction at the same time has not been reported. In our patient, the ampulla was distorted by the pull from the intussusceptum. The pull on the ampulla was so marked that the lower half of her CBD was found on the left side of the midline in a CT scan.

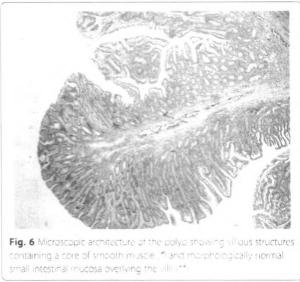

PJS is diagnosed if two out of the three diagnostic criteria (family history, mucocutaneous pigmentation, and intestinal hamartomatosis with typical Peutz–Jegherstype histology) are fulfilled. In cases in which patients had a Peutz–Jeghers polyp that caused biliary obstruction, the patients had been diagnosed as having PJS [3–6]. Our patient did not have any of the other features for the diagnosis of PJS [7, 8]. *STK11* gene testing which can be done to confirm PJS in complement with previous criteria is not available in Sri Lanka [9, 10]. Thus, this lesion was considered a sporadic Peutz–Jeghers polyp.

An initial upper GI endoscopy of our patient did not detect any abnormality. This was probably because the lesion originated beyond the ampulla of Vater and the main bulk of the polyp was in the proximal jejunum as the lead point of the intussusception. Since upper GI endoscopies are commonly carried out only up to the

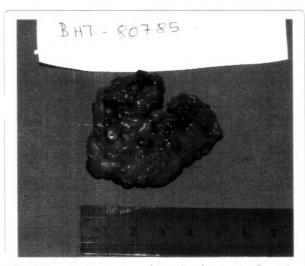

Fig. 5 Macroscopic appearance of the polyp after resection. The stalk was retracted into the mass of polyp, thus not seen in the photograph

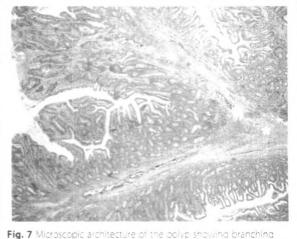

points of villous structures containing a core of smooth inuscle (*)

second part of duodenum, evidence of polyps can be missed. This necessitated a CT enterogram to detect the exact abnormality.

Treatment options adopted previously for similar cases were open polypectomy [6], limited duodenectomy [3], Whipple procedure [4], and endoscopic resection [11]. Data on the safety and efficacy of endoscopic resection of duodenal polyps are sparse [11]. The size of successfully resected polyps from a reported case series is only 15.1 ± 5.1 mm [12]. Because our patient had an intussusception in addition to the polyp this option was not considered.

Patients with PJS have a risk of GI malignancy and so do patients with sporadic Peutz–Jeghers polyps. Guidelines are available for the surveillance of patients with PJS, but no: for patients with sporadic polyps. Our patient is scheduled for follow-up upper GI endoscopy every 3 years according to the guidelines for PJS [10].

Conclusions

New onset obstructive jaundice is not common in young individuals in the absence of gallstones. When such symptoms are associated with features of upper intestinal obstruction, early CT/MR imaging would help to localize a structural anomaly. As there are no specific guidelines available to manage sporadic foregut polyps each case requires tailor-made management.

Abbreviations

ALP, alkaline phosphatase; CBD, common bile duct; CT, computed tomography; GI, gastrointestinal; MRCP, magnetic resonance cholangiopancreatogram; PJS, Peutz-Jeghers syndrome

Acknowledgements

The authors wish to acknowledge Dr H. Nagenthiram and Dr D. A. Herath for taking photographs of specimens, providing images, and processing figures.

Authors' contributions

WSLD followed up the patient, compiled the patient details, and wrote the manuscript. AAP, BDG, DSM, JB, and WSLD were involved in the surgery and the decision method in patient management. UK reported on the histology of the specimen. AAP and BJ revised and restructured the manuscript. All authors read and approved the final manuscript.

Competing interests

The authors declare that they have no competing interests.

Consent for publication

Written informed consent was obtained from the patient for publication of this case report and any accompanying images. A copy of the written consent is available for review by the Editor-in-Chief of this journal.

Author details

¹Post-Graduate Institute of Medicine, University of Colombo, Colombo, Sri Lanka. ²Department of Surgery, Faculty of Medical Sciences, University of Sri Jayewardenepura, Colombo, Sri Lanka. ³Department of Pathology, Faculty of Medical Sciences, University of Sri Jayewardenepura, Colombo, Sri Lanka.

Received: 10 April 2016 Accepted: 24 June 2016 Published online: 15 July 2016

References

- Höchter W, Weingart J, Seib HJ, Ottenjann R. Duodenal polyps. Incidence, histologic substrate and significance. Dtsch Med Wochenschr. 1984;109(31-32):1183-6.
- Morson BC. Some peculiarities in the histology of intestinal polyps. Dis Colon Rectum, 1962;5(5):337–44.
- Meshikhes AW, Al-Saif O, Al-Otaibi M. Duodenal and ampullary obstruction by a Peutz–Jeghers polyp. Eur J Gastroenterol Hepatol. 2000;12(11):1239–41.
- Mandraka F, Zuelke C, Lock G. Cholestasis and vomiting: unusual differential diagnosis in a case of Peutz–Jeghers syndrome. Dtsch Med Wochenschr. 2003;128(18):984–8.
- Pérez-Torres E, Fosado-Gayosso M, Gil-Rojas N, Higuera-de la Tijera Mde F. Duodeno-biliary obstruction in Peutz–Jeghers syndrome. Cir Cir. 2011;79(2):186–90.
- Gentile AT, Bickler SW, Harrison MW, Campbell JR. Common bile duct obstruction related to intestinal polyposis in a child with Peutz–Jeghers syndrome. J Pediatr Surg. 1994;29(12):1584–7.
- Calva D, Howe J. Harnartomatous polyposis syndromes. Surg Clin North Arn. 2008;88(4):779–817.
- Zbuk KM, Eng C. Hamartomatous polyposis syndromes. Nat Clin Pract Gastroenterol Hepatol. 2007;4(9):492–502.
- de Leng WW, Jansen M, Carvalho R, Musler AR, Milne AN, Keller JJ, et al. Genetic defects underlying Peutz–Jeghers syndrome (PJS) and exclusion of the polarity-associated MARK/Par1 gene family as potential PJS candidates. Clin Genet. 2007;72(6):568–73.
- McGarrity TJ, Amos CI, Frazie ML, Wei C. Peutz–Jeghers Syndrome. In: Pagon RA, Adam MP, Ardinger HH, et al., editors. GeneReviews[®] [Internet]. Seattle: University of Washington, Seattle; 1993–2016. Available from: http://www. ncbi.nlm.nih.gov/books/NBK1266/. PMID-26301443.
- Park SM, Ham JH, Kim BW, Kim JS, Kim CW, Kim JI, et al. Feasibility of endoscopic resection for sessile nonampullary duodenal tumors: A multicenter retrospective study. Gastroenterol Res. Pract. 2015;2015:692492.
- Navaneethan U, Lourdusamy D, Mehta D, Lourdusamy V, Venkatesh PGK, Sanaka MR. Endoscopic resection of large sporadic non-ampullary duodenal polyps: efficacy and long-term recurrence. Surg Endos. 2014;28(9):2616–22.

Submit your next manuscript to BioMed Central and we will help you at every step:

- We accept pre-submission inquiries
- · Our selector tool helps you to find the most relevant journal
- · We provide round the clock customer support
- Convenient online submission
- Thorough peer review
- Inclusion in PubMed and all major indexing services
- · Maximum visibility for your research

Submit your manuscript at www.biomedcentral.com/submit



