Proceedings and Abstracts



College of Forensic Pathologists of Sri Lanka

14th Annual Academic Sessions

Bandaranaike Memorial International Conference Hall

Bauddhaloka Mawatha

Colombo 07

4th & 5th of March 2016

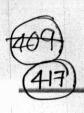

ABSTRACT BOOK - CFPSL 14th Annual Academic Sessions 2016

PP 9

A death due to a rare form of ligature strangulation

Senathunga MMS¹ Hulathduwa SR²

^{1,2} Department of Forensic Medicine, Faculty of Medical Sciences, University of Sri Jayewardenepura

Introduction

Garroting is a particular form of asphyxia whereby a restrictive band, cord or other piece of material is placed around the victim's neck and then tightened manually by means of a stick, rod, pole or other similar object.

Case Report

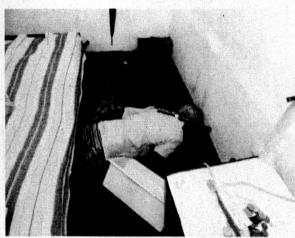

A fresh body of a 79 year old male was found in his room with a ligature round his neck and a polyvinyl chloride(PVC) pipeplaced inside the noose, along with a suicide note. According to the history the deceased was a retired carpenter, who has been bed ridden for more than one year after an accidental fall. He has only taken indigenous medicine and has refused to be treated by doctors. Autopsy revealed a tightly placed ligature horizontally encircling the

upper part of the neck, a PVC pipe used for plumbing inserted inside the noose from the back which was twisted several times to further tighten the noose. Marked oedema, congestion, cyanosis and ecchymotic patches were noted above the level of the ligature. The ligature mark was a parchment-like brown coloured stiff imprint abrasion which horizontally encircling the

neck. All internal structures in the neck including the hyoid bone, the thyroid cartilages and the cricoidswere normal. Hypostasis fixed on the posterior aspect of the body except for the pressure points; was noted. All internal organs normal were macroscopically and microscopically. Toxicology reports for alcohol and poisons were negative.

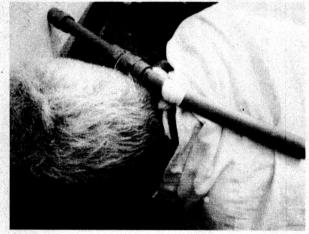

Conclusion

In the absence of defense injuries, struggle in the scene, poisons and alcohol and in the presence of a suicide note it is more suggestive of suicidal garroting.